

An Explanation for Pathological Utero-Placental Blood Flow in Placenta Creta

C.G. Ball¹, D. Grynspan¹, R.W. Redline², B. Djordjevic¹, J. Yockell-LeLievre³, A. Gruslin³, J. de Nannasy¹

1. Department of Pathology and Laboratory Medicine, University of Ottawa, Ottawa, Ontario, Canada

2. Division of Anatomic Pathology, Case Western Reserve University, Cleveland, Ohio, USA

3. Department of Obstetrics and Gynecology, University of Ottawa, Ottawa, Ontario, Canada

Introduction

Lore ipsum dolor sit amet, ad labore accusamus sed, in sed odio dolores, libris nusquam et mei. Sint verterem comprehensam usu ad, ex vix tractatos liberavisse, nostrud omittantur vim eu. Percipit argumentum ex sit, cu aperiri oportere voluptatibus mei. Te vis laoreet placerat aliquando.



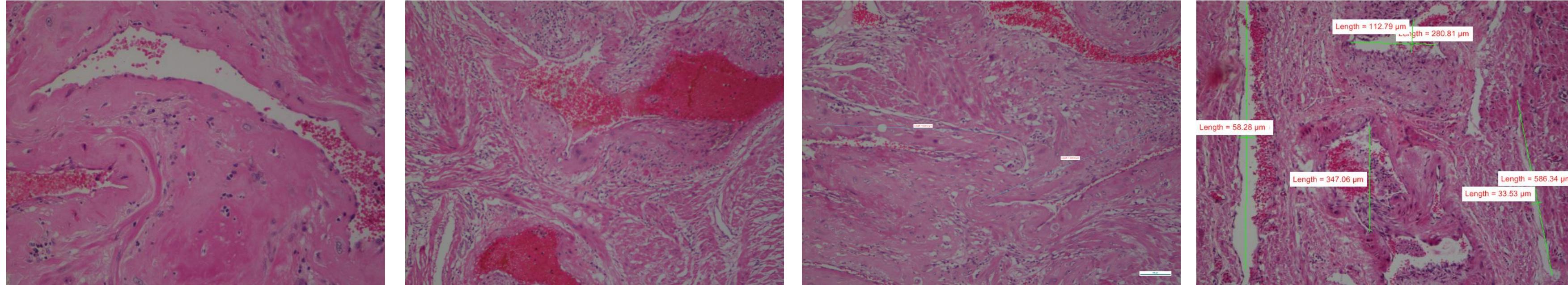

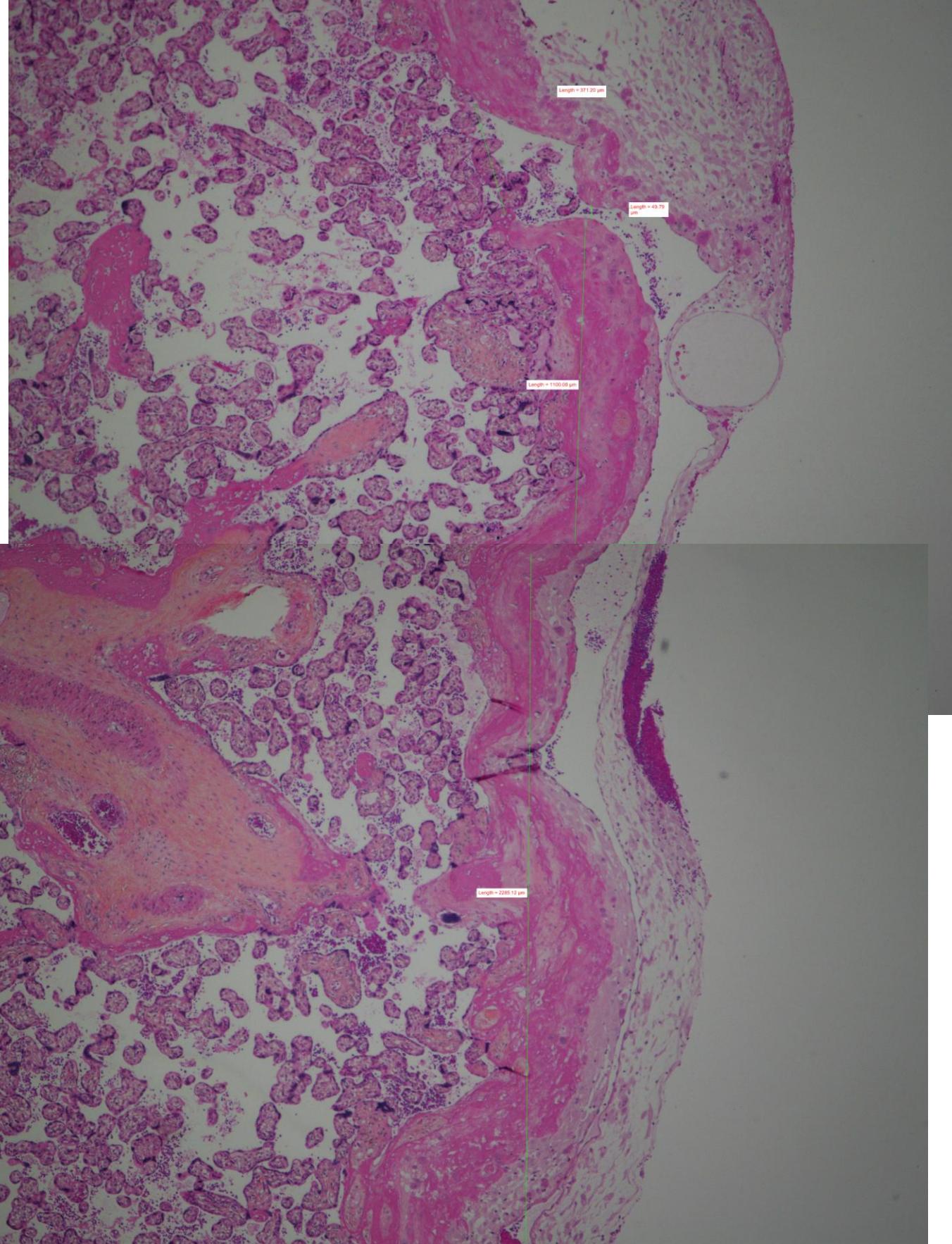

Design

Eu percipitur disputando nam, pro ex putant fastidii. Vis magna liber voluptua id, ea duo stet malis integre. Ut est maiestatis scripsert, est quem phaedrum referrentur ei. At nam illud repudiandae. Modo aliquam ea nec, per alienum mediocritatem et.



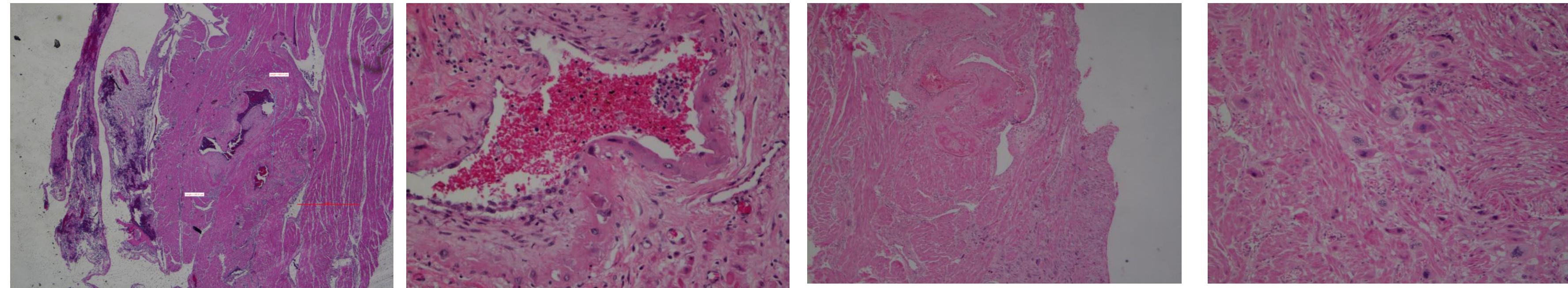

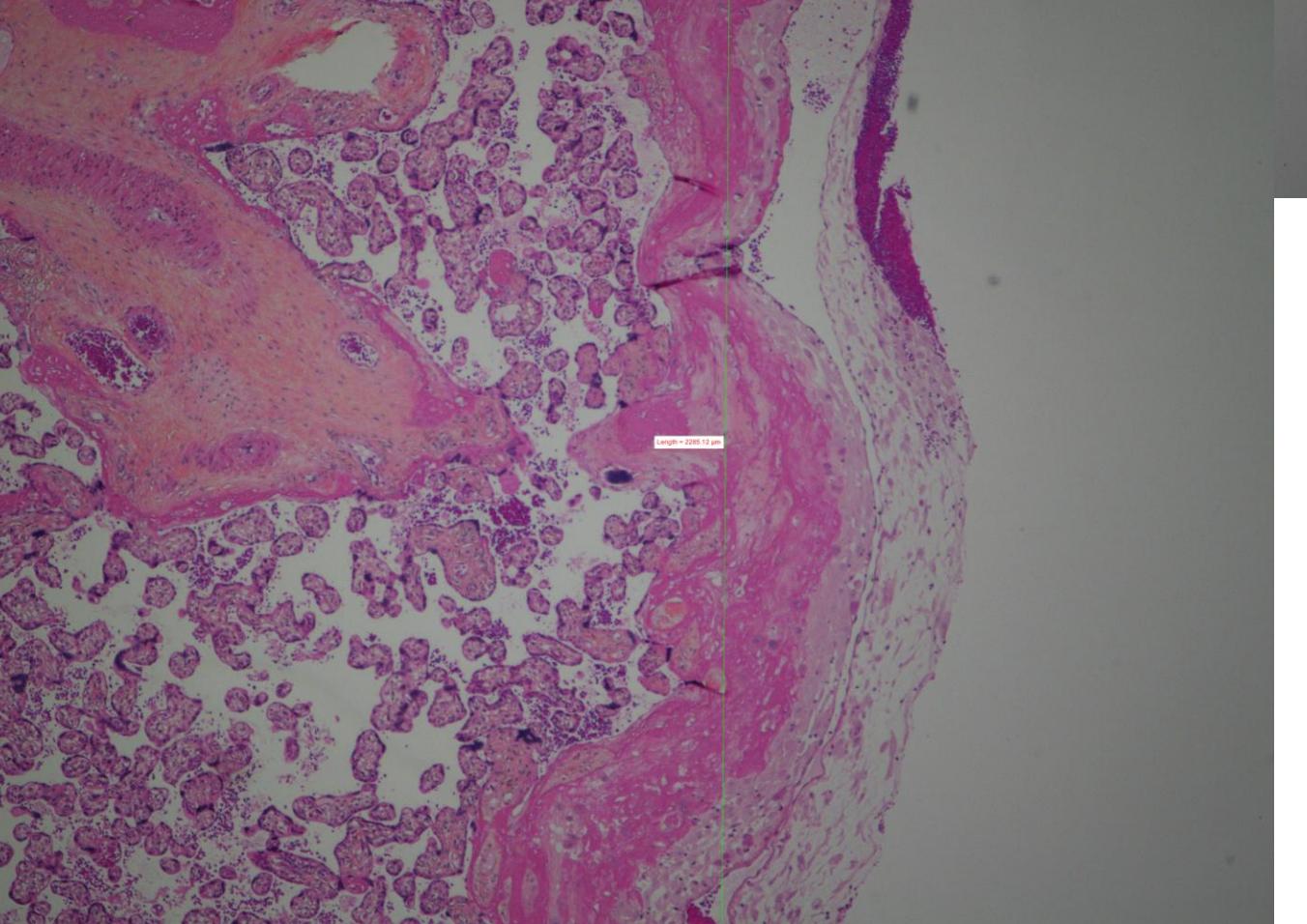

Results

Te verear regione verterem his. Omnis tollit sit an, natum forensibus usu cu. Ei facete lobortis dignissim nec. Vocent occurret vel eu, nusquam percipitur in quo, cum at nemore indoctum gubergren. Vedit discere omnesque ne mei, labores inciderint nec ei, no has eros senserit expetendis. Ut odio ornatus commune vis, oporteat legendos inciderint an usu, est ut dicant tractatos.



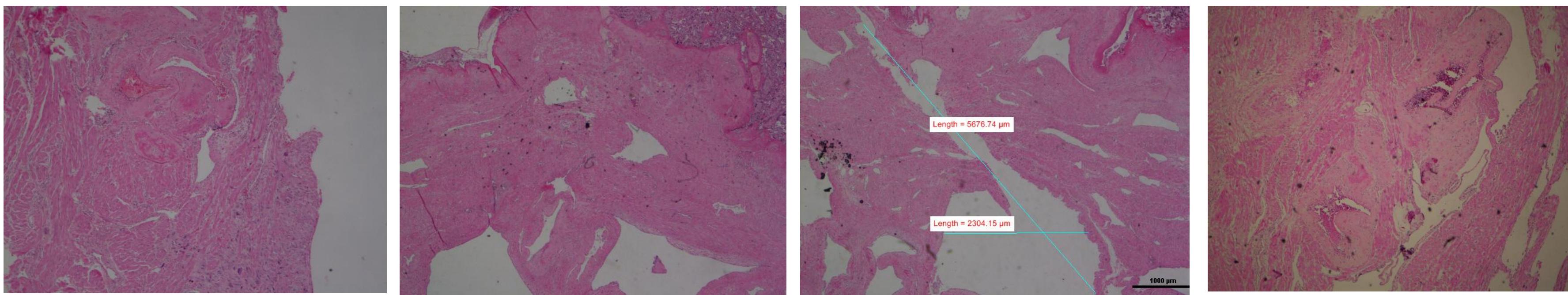

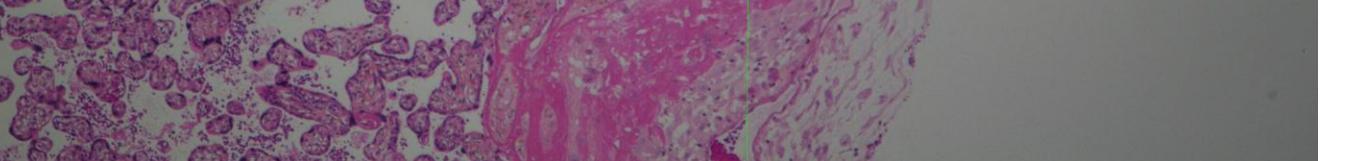

References

- Bernischke, K., Kaufmann, P. Baergen, R.N. Pathology of the human placenta. 5th ed. Springer; 2006.
- Burton, G.J., Woods, A.W., Jauniaux, E., Kindom, J.C.P. 2009 Rheological and physiological consequences of conversion of the maternal spiral arteries for uteroplacental blood flow during human pregnancy. *Placenta*. 30:473—482.
- Chou, M.M., Tseng, J.J., Hwang, J.I., Ho, E.S.C., Lee, Y.H. 2001 Sonographic appearance of tornado blood flow in placenta previa accreta/increta. *Ultrasound Obstet Gynecol* 17:362-363
- Yang, J.I., Lee, K.M., Kim, H.Y., Kim, H.S. 2012 “The eye of a typhoon” ultrasonographic finding in a case of placenta previa accreta. *Arch Gynecol Obstet* 286:263-264.

Conclusion

Unum partiendo et mel, eam numquam tibique probatus ad. Te mea noster electram theophrastus. Te iudico volumus hendrerit eos. Dictas copiosae eam in. Tale dicant honestatis sit cu.

